**Figure 1:** Ultrasonography reveals massive ascites (a) and a 16 cm × 12 cm multiseptated ovarian tumor with a solid component (b). (c) Computed tomography of the abdomen and pelvis displays an ovarian mass about 20 cm × 18 cm



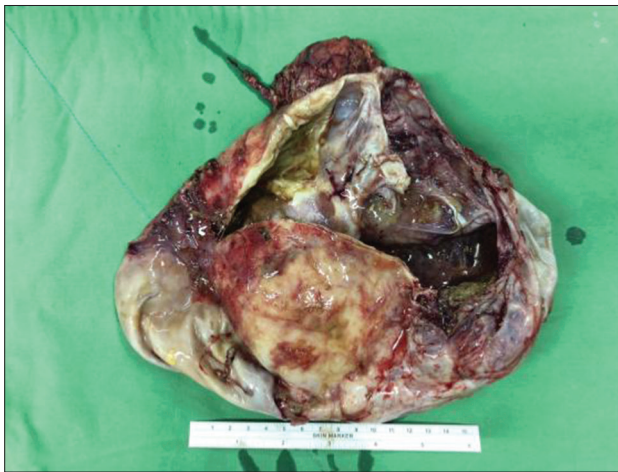

**Figure 2:** Grossly, the ovarian tumor is 20 cm × 16 cm in diameter with 4800 mL of serous fluid, fat, and hair inside



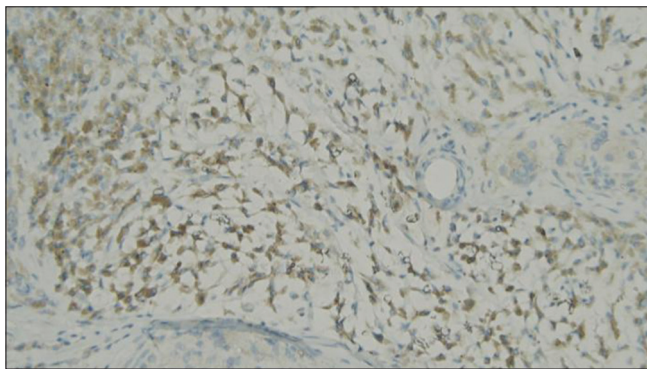

**Figure 3:** The glial tissue embedded in the seeding specimen is immunoreactive for glial fibrillary acidic protein (GFAP, shown in brown, ×200)

**DISCUSSION**

GP is a rare condition accompanied by ovarian teratoma. Teratomas often occur in young females. Patients with GP may experience pseudo-Meigs’ syndrome which presents with teratomas, ascites, and pleural effusion [4]. Nevertheless, a small

lesion with GP may be overlooked preoperatively, even after radiologic, sonographic, and clinical studies. The patient in our case presented with a teratoma with pseudo-Meigs’ syndrome in a postmenopausal status.

GP is mature neural glial tissue implanted onto the peritoneal surface. It is often seen in immature teratomas and rarely in mature teratomas [3]. GP implants seem stable after a long time but may progress to malignancy on rare occasions [5]. The underlying mechanism of GP malignant transformation is not clear. The origin of the GP peritoneal implant may be rupture of a teratoma. Several reports showed the genetic background of GP is different from that of a teratoma [6,7]. Most cases of GP have a benign course without further chemotherapy [8]. Our case also had an uneventful course for 6 months after surgery. However, the patient should be followed up long term due to the potential of malignant transformation [9].

Most GP accompany immature teratomas. Several case reports show immature GP and immature teratomas can have an adverse prognosis [5,10]. Previous reports showed good outcomes in patients with mature teratomas and GP [3,9]. Our case was also a rare combination of GP and a mature teratoma. The prognosis in our patient is good.

Imaging studies, including CT scan, magnetic resonance imaging, and sonography, can provide the diagnosis of teratomas and GP. Teratomas are easily diagnosed on CT scans showing lipid materials [11]. Most teratomas are unilateral [11]. However, few studies have shown the image characteristics of GP. Previous reports showed CT scans of GP could include multiple peritoneal nodules, omental cake, and ascites. Peritoneal nodules range from 0.3 to 1.2 cm in diameter [12]. The CT image study in our case also showed peritoneal seeding, ascites, and a unilateral teratoma, consistent with previous reports.

Treatment of a teratoma with GP depends on the characteristics of the teratoma. Unilateral salpingo-oophorectomy with extensive GP nodule biopsy is suggested for mature or immature teratomas in young women who want to preserve fertility [3]. Ovarian cystectomy can also be performed for young females with mature cystic teratomas [9]. Adjuvant chemotherapy with bleomycin, etoposide, and cisplatin is prescribed for immature teratomas [9]. Our patient was a postmenopausal woman, and she asked for the removal of both the uterus and adnexa. Therefore, a total hysterectomy, bilateral adnexectomy, and extensive peritoneal biopsy were performed.

**CONCLUSION**

We present a postmenopausal woman with a mature cystic teratoma, GP, and massive ascites. We suggest that GP be considered in patients with teratomas and massive ascites. Radiological diagnosis is challenging due to the rarity of GP. Continued follow-up of patients with teratomas and GP is mandatory.

**Declaration of patient consent**

The authors certify that the patient has obtained an appropriate patient consent form. In the form, the patient has given her consent for images and other clinical information to be

reported in the journal. The patient understands that her name and initials will not be published and due efforts will be made to conceal her identity, but anonymity cannot be guaranteed.

#### Financial support and sponsorship

Nil.

#### Conflicts of interest

There are no conflicts of interest.

#### REFERENCES

1. Ding DC, Chen SS. Conservative laparoscopic management of ovarian teratoma torsion in a young woman. *J Chin Med Assoc* 2005;68:37-9.
2. Birge O, Kayar I, Akgor U, Erkan MM. Huge immature teratoma of the ovary with gliomatosis peritonei in childhood. *Proc Obstet Gynecol* 2016;6:1-9.
3. Das CJ, Sharma R, Thulkar S, Mukhopadhyay S, Deka D, Mannan R, et al. Mature ovarian teratoma with gliomatosis peritonei – A case report. *Indian J Cancer* 2005;42:165-7.
4. Khan J, McClennan BL, Qureshi S, Martell M, Iyer A, Bokhari SJ, et al. Meigs syndrome and gliomatosis peritonei: A case report and review of literature. *Gynecol Oncol* 2005;98:313-7.
5. Dadmanesh F, Miller DM, Swenerton KD, Clement PB. Gliomatosis peritonei with malignant transformation. *Mod Pathol* 1997;10:597-601.
6. Ferguson AW, Katabuchi H, Ronnett BM, Cho KR. Glial implants in gliomatosis peritonei arise from normal tissue, not from the associated teratoma. *Am J Pathol* 2001;159:51-5.
7. Kwan MY, Kalle W, Lau GT, Chan JK. Is gliomatosis peritonei derived from the associated ovarian teratoma? *Hum Pathol* 2004;35:685-8.
8. Liang L, Zhang Y, Malpica A, Ramalingam P, Euscher ED, Fuller GN, et al. Gliomatosis peritonei: A clinicopathologic and immunohistochemical study of 21 cases. *Mod Pathol* 2015;28:1613-20.
9. Wang J, Xu J, Zhang M, Li B. Gliomatosis peritonei with bilateral ovarian teratomas: A report of two cases. *Oncol Lett* 2016;12:2078-80.
10. Müller AM, Söndgen D, Strunz R, Müller KM. Gliomatosis peritonei: A report of two cases and review of the literature. *Eur J Obstet Gynecol Reprod Biol* 2002;100:213-22.
11. Outwater EK, Siegelman ES, Hunt JL. Ovarian teratomas: Tumor types and imaging characteristics. *Radiographics* 2001;21:475-90.
12. England RA, deSouza NM, Kaye SB. Gliomatosis peritonei: MRI appearances and its potential role in follow up. *Br J Radiol* 2007;80:e101-4.