

Contents lists available at ScienceDirect

Tzu Chi Medical Journal

journal homepage: www.tzuchimedjnl.com



Pathology Page

Pathological findings of ketamine ureteritis

Jiann-Der Wu^a, Chun-Liang Tung^a, Cheng-Sheng Chen^b, Shu-Mei Chang^{a,*}

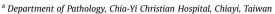

^b Department of Urology, Chia-Yi Christian Hospital, Chiayi, Taiwan



ARTICLE INFO

Article history:
Received 25 November 2015
Received in revised form
7 December 2015
Accepted 23 December 2015
Available online 26 February 2016

A 35-year-old man with a history of ketamine abuse for 2 years came to our outpatient clinic with dysuria and urinary frequency for 2 weeks. Acute urinary retention and gross hematuria occurred the next day after cystoscopy and hydrodistention of the bladder. He was admitted for blood clot evacuation under the impression of ketamine cystitis with blood clot tamponade in the bladder. He had repeated lower urinary tract symptoms and gross hematuria afterward. Six months later, an intravenous urogram performed for left flank pain showed left hydronephrosis and hydroureter with stenosis in the left distal ureter (Fig. 1). He underwent an ureteroscopic optic ureterotomy and placement of a double-J stent. A ureteroscopic biopsy from the left ureter was performed to exclude the possibility of a tumor.

The biopsy specimen from the left ureter consisted of two reddish-brown soft-tissue fragments measuring up to $0.9 \times 0.2 \times 0.1 \text{ cm}^3$. Microscopic examination of the histologic sections revealed denudation of most of the overlying urothelium, with reactive regenerative changes in the residual urothelium that showed mildly hyperchromatic nuclei (Fig. 2). The regenerative epithelium stained positive for CK7 and negative for p53 on immunohistochemical stains. In addition, there was stromal edema, diffuse chronic inflammatory infiltration, and active granulation tissue in the subepithelial connective tissue. The granulation tissue also extended into the muscle layer. The inflammatory infiltrates were mainly composed of lymphocytes and only a few

Chronic ketamine abuse is known to cause upper and lower urinary tract destruction [1–6]. Lower urinary tract symptoms occur in about 20–30% of ketamine abusers [4]. The pathological findings of ketamine-induced cystitis have been well-studied [5,6]; however, the pathology of ketamine-induced upper urinary tract damage is rarely reported [7,8]. We found a case report of chronic recreational ketamine abuse with renal failure which mentioned ureteral histologic findings with florid nephrogenic metaplasia and

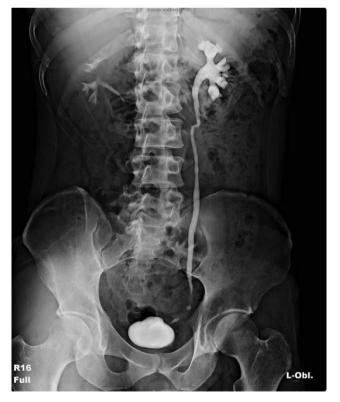

Fig. 1. Intravenous urogram shows left hydronephrosis and hydroureter. The left distal

E-mail address: cych07257@gmail.com (S.-M. Chang).

eosinophils. This morphology was compatible with ketamine ureteritis and negative for evidence of malignancy.

Conflicts of interest: none.

^{*} Corresponding author. Department of Pathology, Chia-Yi Christian Hospital, 539, Zhongxiao Road, Chiayi, Taiwan. Tel.: +886 5 2765041x7514; fax: +886 5 2781961.

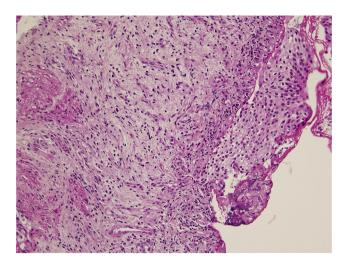

Fig. 2. Histological section from the left ureter (hematoxylin and eosin $200\times$) shows focal loss of the lining urothelium. The subepithelial connective tissue is edematous, with active proliferation of granulation tissue and some lymphocyte infiltration. The granulation tissue also extends into the muscle layer. The residual urothelium is reactive and mildly hyperchromatic.

focal intestinal metaplasia [7]. The authors of that study suggested that unusual ureteric metaplasia in a young person should raise the possibility of ketamine abuse. In a study by Lee et al [8], biopsy was performed during ureteroscopy on three of the nine patients with ketamine-related bilateral hydronephrosis, and the pathological findings showed ureteritis cystica and glandularis in one patient's

ureteral specimen, inflammation with eosinophilia infiltration in another patient's ureteral specimen, and a fibroepithelial polyp in the third patient's specimen. A review of the literature revealed that eosinophils are usually present in the ureter or bladder tissue and show either prominent or scattered distribution [6–8]. In our case, the inflammatory infiltration was mainly composed of lymphocytes, with few eosinophils. No mucosal metaplasia or polypoid lesion was found.

We suggest that ketamine ureteritis should be included in the differential diagnosis of patients with a history of drug abuse presenting with symptoms and signs of ureteritis and ureter stenosis.

References

- Huang LK, Wang JH, Shen SH, Lin AT, Chang CY. Evaluation of the extent of ketamine-induced uropathy: the role of CT urography. Postgrad Med J 2014;90: 185–90.
- [2] Huang PW, Meng E, Cha TL, Sun GH, Yu DS, Chang SY. 'Walking-stick ureters' in ketamine abuse. Kidney Int 2011;80:895.
- [3] Chiang IN, Chang SJ, Yang SSD, Hsieh CH. Ketamine abuse associated with vesicoureteral reflux. Incont Pelvic Floor Dysfunct 2010;4:57–8.
- [4] Middela S, Pearce I. Ketamine-induced vesicopathy: a literature review. Int J Clin Pract 2011:65:27—30.
- [5] Huang YC, Jeng CM, Cheng TC. Ketamine-associated ulcerative cystitis. Tzu Chi Med J 2008;20:144–6.
- [6] Chu PS, Ma WK, Wong SCW, Chu RW, Cheng CH, Wong S, et al. The destruction of the lower urinary tract by ketamine abuse: a new syndrome? BJU Int 2008:102:1616–22
- [7] Hopcroft SA, Cottrell AM, Mason K, Abrams P, Oxley JD. Ureteric intestinal metaplasia in association with chronic recreational ketamine abuse. J Clin Pathol 2011:64:551–2.
- [8] Lee HY, Hsu YC, Hsu CY, Chou ECL, Li CC, Juan YS, et al. Upper urinary tract damage caused by ketamine snorting: a report of nine cases. Urol Sci 2015;26: 182-5