ELSEVIER

Contents lists available at ScienceDirect

Tzu Chi Medical Journal

journal homepage: www.tzuchimedjnl.com



Pathology Page

Extranodal natural killer/T-cell lymphoma, nasal type

Wen-Chih Huang, Chien-Chen Tsai*

Department of Anatomic Pathology, Far Eastern Memorial Hospital, New Taipei, Taiwan



ARTICLE INFO

Article history: Received 9 April 2014 Received in revised form 16 April 2014 Accepted 18 April 2014

A 62-year-old man with hypertension and diabetes presented with rhinorrhea, blood-tinged nasal discharge, intermittent fever, and body weight loss of more than 10 kg over 3 months. He had visited local clinics several times and had been treated under the diagnosis of chronic rhinosinusitis. The condition did not improve, and so he came to our clinic for help. Laboratory data were within reference levels. Computed tomography revealed chronic rhinosinusitis. Nasal cavity, sinus, and nasopharyngeal biopsies were performed. Histopathology showed variably sized atypical lymphoid cells with irregular nuclei infiltrate in the stroma, an angiodestructive growth pattern, and necrosis (Fig. 1). Immunohistochemically, these cells were positive for CD3 and CD56 (Fig. 2). Epstein-Barr virus (EBV) in situ hybridization was positive in the tumor cells (Fig. 2, inset). Nasal-type natural killer/T (NK/T)-cell lymphoma was diagnosed. EBV serology revealed positive results for EBV viral capsid antigen immunoglobulin G and EBV nuclear antigen immunoglobulin G. The patient received chemotherapy.

Nasal-type NK/T-cell lymphoma is an aggressive lymphoma and is prevalent in Asia, and Central and South America. It occurs most commonly in the upper aerodigestive tract; however, extranasal sites can also be involved. The key diagnostic features are polymorphous lymphoid infiltrate with angioinvasion, demonstration of an NK/T-cell immunophenotype, and EBV in the tumor cells. The prognosis is mainly related to the location and stage of the tumor at diagnosis. An overall poor outcome has been noted in historical series. For patients with localized disease (stage I or II), combined modality therapy with radiation and chemotherapy is

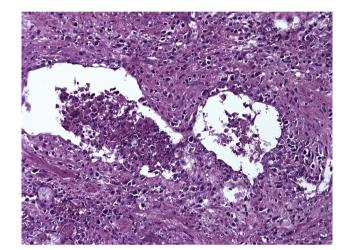

Fig. 1. Histopathology shows atypical lymphoid cell infiltrate with an angiodestructive growth pattern (hematoxylin–eosin stain, $200\times$).

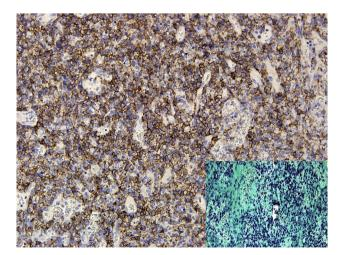

Fig. 2. Immunostaining with CD56. The inset shows Epstein—Barr encoding region *in situ* hybridization

E-mail address: pathologytcc@gmail.com (C.-C. Tsai).

Conflicts of interest: none.

^{*} Corresponding author. Department of Anatomic Pathology, Far Eastern Memorial Hospital, 21, Section 2, Nanya South Road, New Taipei, Taiwan. Tel.: +886 2 77282073; fax: +886 2 77282060.

recommended. The definitive treatment option for patients with a disseminated disease (stage III or IV) is uncertain, and clinical trials are ongoing.

Further reading

[1] Au WY, Weisenburger DD, Intragumtornchai T, Nakamura S, Kim WS, Sng I, et al. Clinical differences between nasal and extranasal natural killer/T-cell

- lymphoma: a study of 136 cases from the International Peripheral T-Cell Lymphoma Project, Blood 2009;113:3931–7.
- [2] Suzuki R, Suzumiya J, Yamaguchi M, Nakamura S, Kameoka J, Kojima H, et al. Prognostic factors for mature natural killer (NK) cell neoplasms: aggressive NK cell leukemia and extranodal NK cell lymphoma, nasal type. Ann Oncol 2010;21:1032–40.
- [3] Yamaguchi M, Tobinai K, Oguchi M, Ishizuka N, Kobayashi Y, Isobe Y, et al. Phase I/II study of concurrent chemoradiotherapy for localized nasal natural killer/T-cell lymphoma: Japan Clinical Oncology Group Study JCOG0211. J Clin Oncol 2009;27:5594—600.